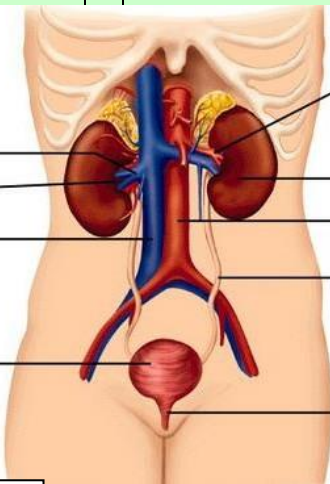
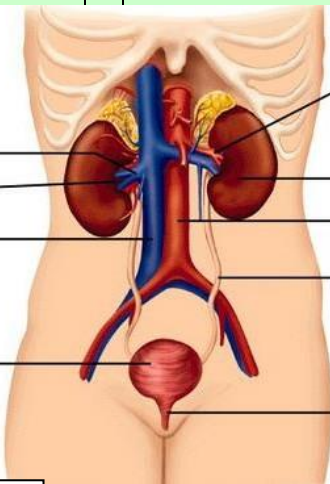
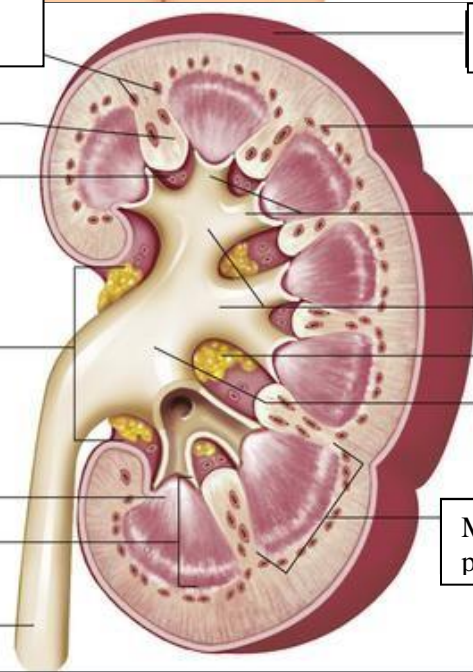


WORKSHEETS (LEMBAR KERJA)

Mata Kuliah	: Anatomi
Materi	: Anatomi Urinari
NIM>Nama Mahasiswa	: 2110101018/Heni Indriani

No	Keterangan	Pembahasan
1	<p>Urinary System</p>  <p>Renal vein</p> <p>Hilum</p> <p>Inferior vena cava</p> <p>Urinary bladder</p>	 <p>Renal arteri</p> <p>Kidney</p> <p>Abdominal aorta</p> <p>Ureter</p> <p>Uretra</p>
	<p>Interlobular arteries</p> <p>Renal colum</p> <p>Renal sinus</p> <p>Hilum</p> <p>Renal papilla of pyramid</p> <p>Medullary</p> <p>Ureter</p>	 <p>Renal capsule</p> <p>Cortex</p> <p>Minuor calyces</p> <p>Major calyces</p> <p>Fat in renal sinus</p> <p>Renal pelvis</p> <p>Medullary pyramid</p>