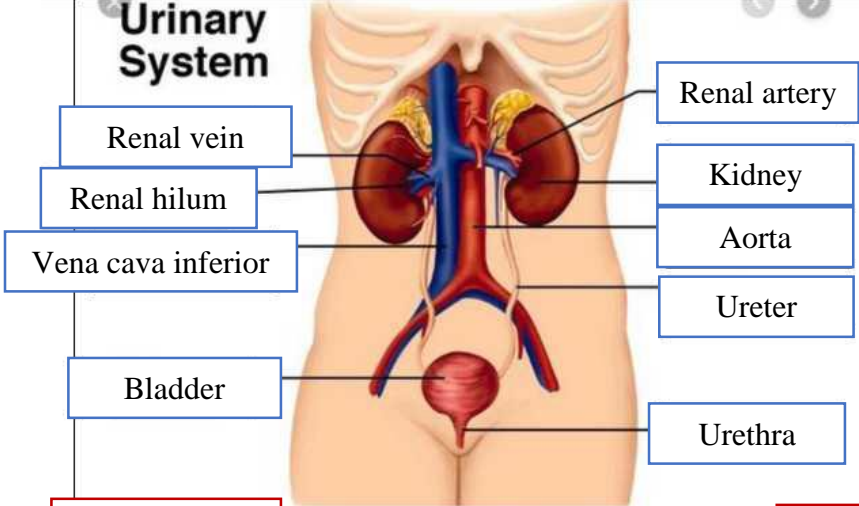
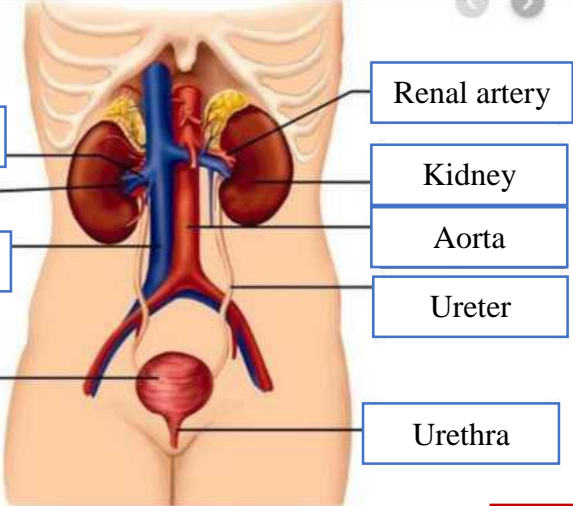
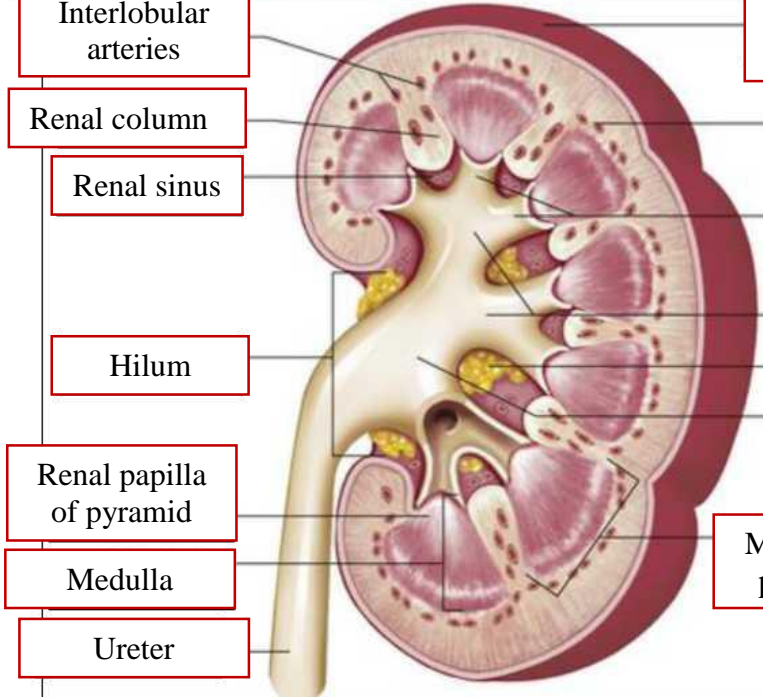
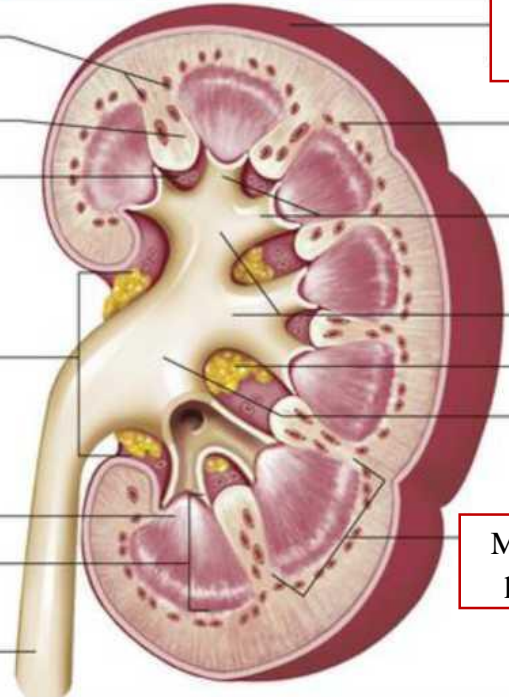


WORKSHEETS (LEMBAR KERJA)

Mata Kuliah	Anatomi
Materi	Anatomi Urinari
NIM>Nama Mahasiswa	2110101023 / Amalia Zidny

No	Keterangan	Pembahasan
1.	<p>Urinary System</p>  <p>Renal vein</p> <p>Renal hilum</p> <p>Vena cava inferior</p> <p>Bladder</p>	 <p>Renal artery</p> <p>Kidney</p> <p>Aorta</p> <p>Ureter</p> <p>Urethra</p>
2.	 <p>Interlobular arteries</p> <p>Renal column</p> <p>Renal sinus</p> <p>Hilum</p> <p>Renal papilla of pyramid</p> <p>Medulla</p> <p>Ureter</p>	 <p>Renal capsule (fibrous)</p> <p>Cortex</p> <p>Minor calyces</p> <p>Major calyces</p> <p>Fat in renal sinus</p> <p>Renal pelvis</p> <p>Medullary pyramid</p>