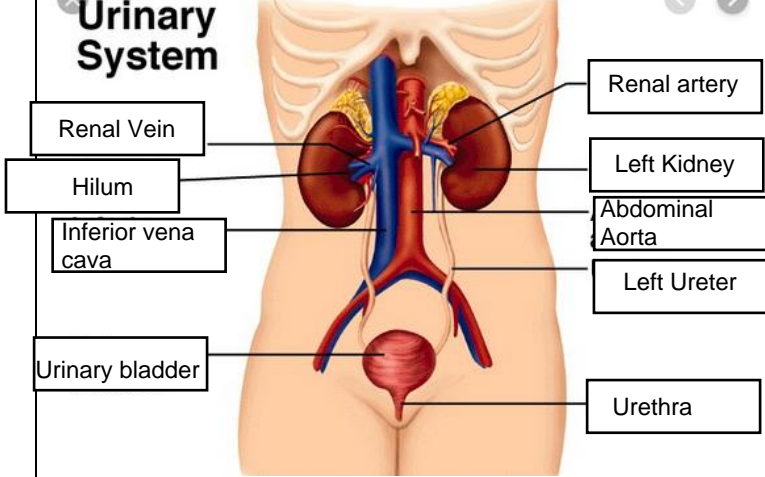
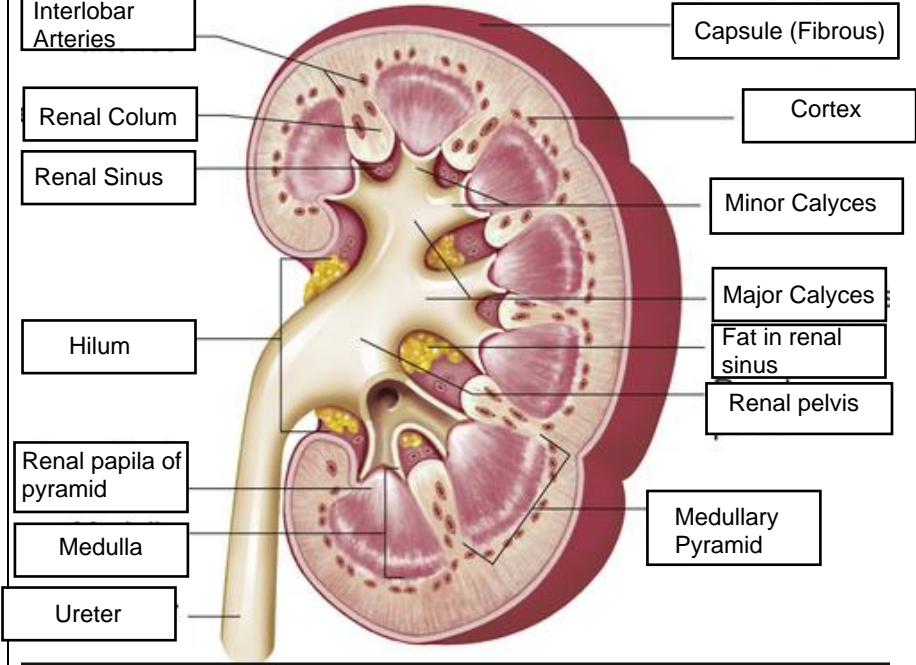


**WORKSHEETS (LEMBAR KERJA)**

<b>Mata Kuliah</b>	: <b>Anatomi</b>
<b>Materi</b>	: <b>Anatomi Urinari</b>
<b>NIM&gt;Nama Mahasiswa</b>	: <b>2110101092/Dinanda Dwi Setyorini</b>

No	Keterangan	Pembahasan
1	<p><b>Urinary System</b></p>  <p>Labels on the left side of the diagram:</p> <ul style="list-style-type: none"> <li>Renal Vein</li> <li>Hilum</li> <li>Inferior vena cava</li> <li>Urinary bladder</li> </ul> <p>Labels on the right side of the diagram:</p> <ul style="list-style-type: none"> <li>Renal artery</li> <li>Left Kidney</li> <li>Abdominal Aorta</li> <li>Left Ureter</li> <li>Urethra</li> </ul>	
	 <p>Labels on the left side of the diagram:</p> <ul style="list-style-type: none"> <li>Interlobar Arteries</li> <li>Renal Colum</li> <li>Renal Sinus</li> <li>Hilum</li> <li>Renal papila of pyramid</li> <li>Medulla</li> <li>Ureter</li> </ul> <p>Labels on the right side of the diagram:</p> <ul style="list-style-type: none"> <li>Capsule (Fibrous)</li> <li>Cortex</li> <li>Minor Calyces</li> <li>Major Calyces</li> <li>Fat in renal sinus</li> <li>Renal pelvis</li> <li>Medullary Pyramid</li> </ul>	