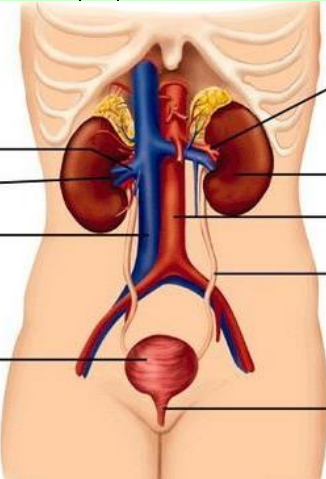
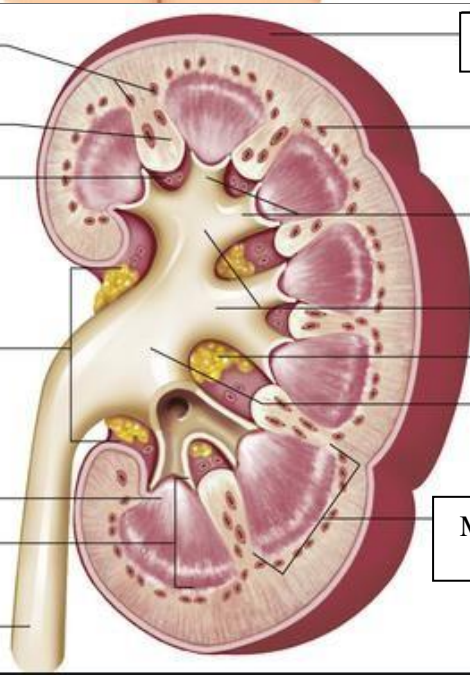


**WORKSHEETS (LEMBAR KERJA)**

<b>Mata Kuliah</b>	: <b>Anatomi</b>
<b>Materi</b>	: <b>Anatomi Urinari</b>
<b>NIM&gt;Nama Mahasiswa</b>	: <b>2110101098/Renita Pramesti Ardita Putri</b>

No	Keterangan	Pembahasan
----	------------	------------

1	<b>Urinary System</b>	
	Renal Vein	Renal Artery
	Hilum	Kidney
	Vena Cava	Aorta
	Urinary Bladder	Ureter
		Urethra

Interlobular arteries		Fibrous Capsule
Renal column		Cortex
Renal sinus		Minor calyx
Adipose tissue in renal pelvis		Major calyx
Renal papilla of pyramid		Fat
Medulla		Renal pelvis
Ureter		Medulla pyramid