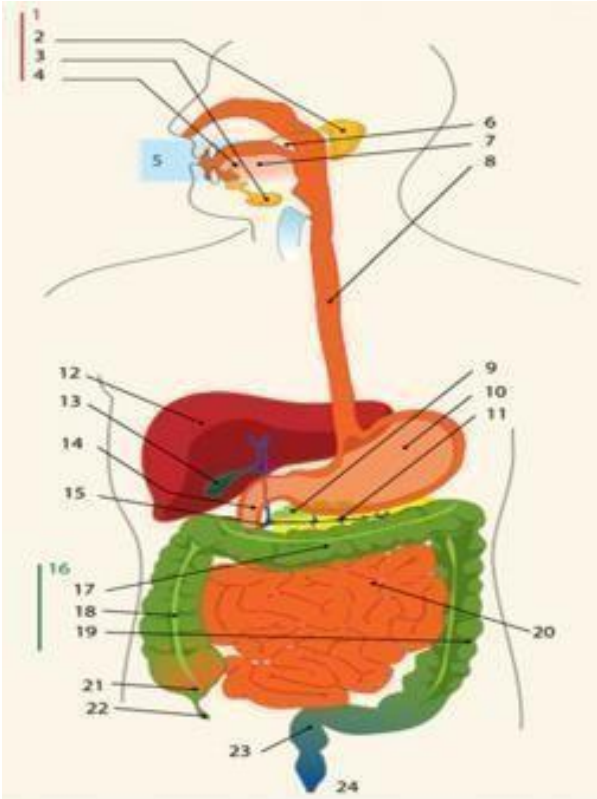
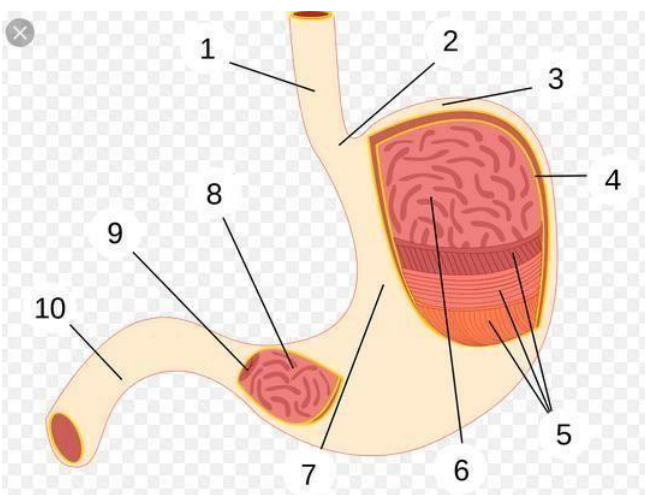


**WORKSHEETS (LEMBAR KERJA)**

<b>Mata Kuliah</b>	<b>: Anatomi</b>
<b>Materi</b>	<b>: Anatomi Digesti</b>
<b>NIM&gt;Nama Mahasiswa</b>	<b>: 2110101053/Fitriyanti jaya</b>

No	Keterangan	Pembahasan
1		<ol style="list-style-type: none"> <li>1. Salivary glands</li> <li>2. Parotid</li> <li>3. Submandibular</li> <li>4. Sublingual</li> <li>5. Mouth</li> <li>6. Sinus</li> <li>7. Oral Cavity</li> <li>8. Esophagus</li> <li>9. Pancreas</li> <li>10. Ventriculus</li> <li>11. Pancreatic duct</li> <li>12. Liver</li> <li>13. Gallbladder</li> <li>14. Duodeum</li> <li>15. Common bile duct</li> <li>16. Large Intestine</li> <li>17. Transverse colon</li> <li>18. Ascending colon</li> <li>19. Descending colon</li> <li>20. Small intestine</li> <li>21. Cecum</li> <li>22. Vermiform Appendix</li> <li>23. Rectum</li> <li>24. Anal canal/Anus</li> </ol>
		<ol style="list-style-type: none"> <li>1. Esophagus</li> <li>2. Cardia</li> <li>3. Fundus</li> <li>4. Selaput lendir</li> <li>5. Lapisan otot</li> <li>6. Mukosa lambung</li> <li>7. Tubuh lambung</li> <li>8. Pyloric antrum</li> <li>9. Pylorus</li> <li>10. duodenum</li> </ol>
No	Keterangan	Pembahasan
		T ransverse Col n

