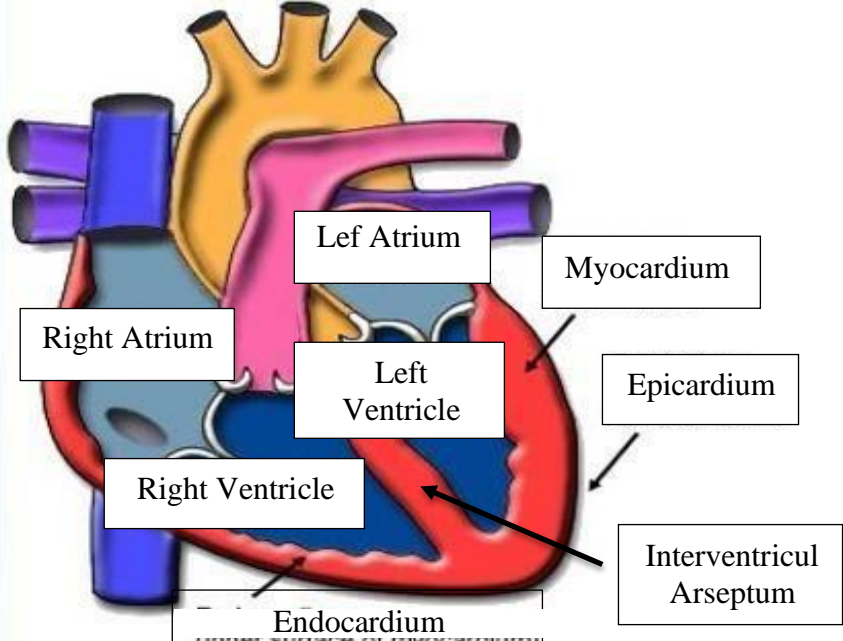
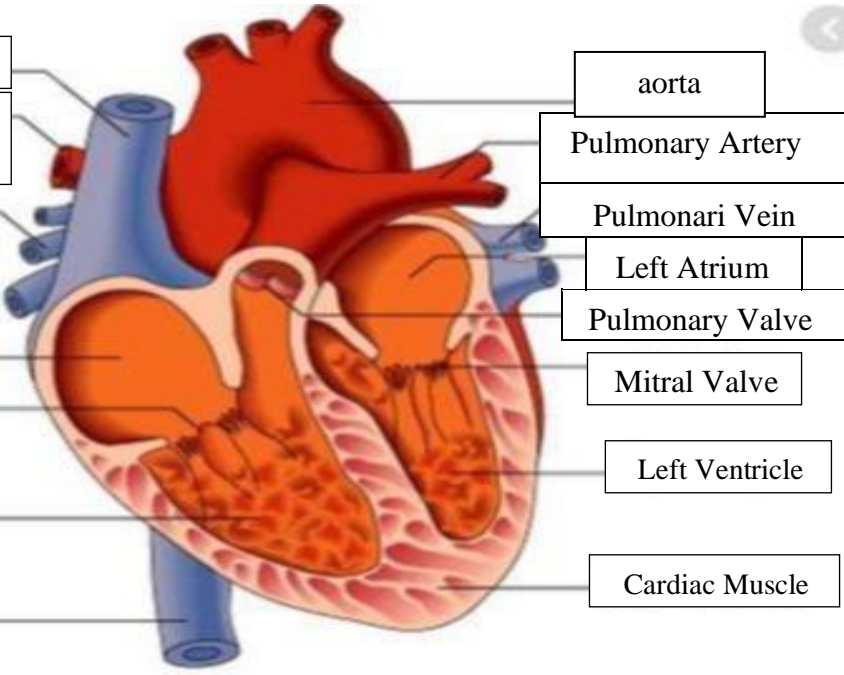
WORKSHEET (LEMBAR KERJA)

Mata Kuliah	: Anatomi
Materi	: Anatomi Respirasi
NIM>Nama Mahasiswa	: 2110101018 / Heni Indriani

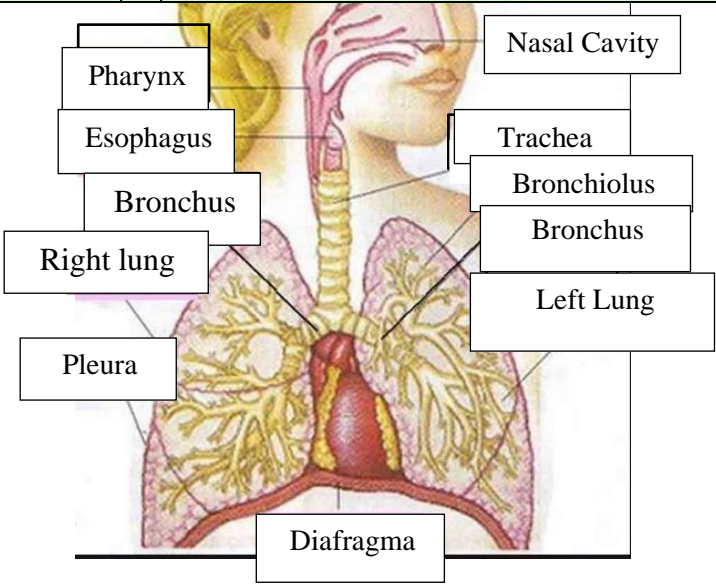
No	Keterangan	Pembahasan
1		 <p>This diagram shows a cross-section of the heart wall and its internal chambers. The chambers are labeled as Right Atrium, Left Atrium, Right Ventricle, and Left Ventricle. The wall layers are labeled as Endocardium (inner surface of myocardium), Myocardium, and Epicardium. The Interventricular Arseptum is also indicated.</p>
2	<ul style="list-style-type: none"> Superior vena cava Artery Pulmonary Dextra Pulmonary veins Right atrium Tricuspid valve Right ventricle Inferior vena cava 	 <p>This diagram shows a cross-section of the heart with its major vessels and valves. The vessels are labeled as Superior vena cava, Inferior vena cava, Pulmonary Artery, and Pulmonary Vein. The valves are labeled as Tricuspid valve, Pulmonary Valve, and Mitral Valve. The chambers are labeled as Right atrium, Right ventricle, Left Atrium, and Left Ventricle. The Cardiac Muscle is also labeled.</p>

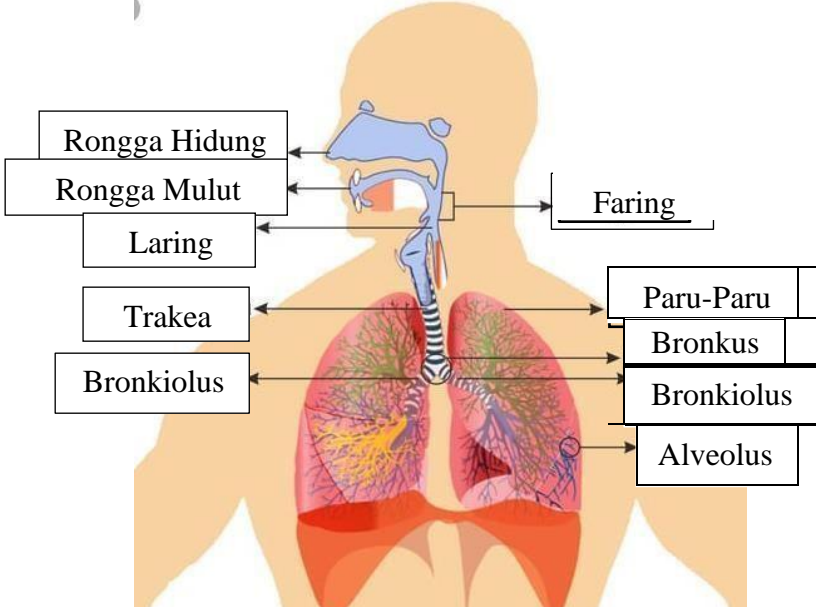
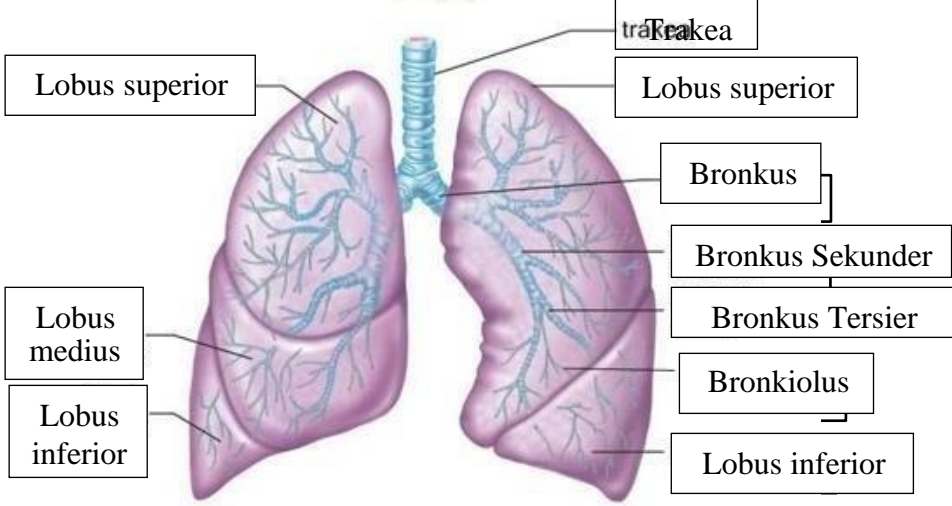
3



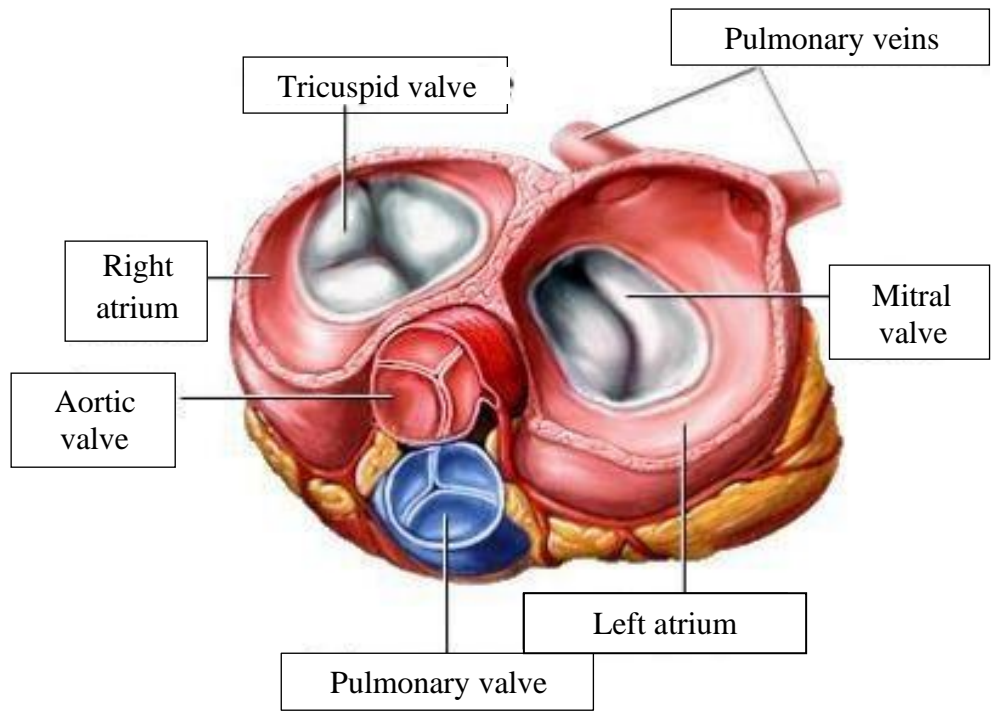

WORKSHEETS (LEMBAR KERJA)

Mata Kuliah	: Anatomi
Materi	: Anatomi Respirasi
NIM>Nama Mahasiswa	: 2110101021 / Syarah Khairunnisa Ramadhani

No	Keterangan	Pembahasan
1		 <p>The diagram illustrates the human respiratory system. Labels on the left side include: Pharynx, Esophagus, Bronchus, Right lung, Pleura, and Diafragma. Labels on the right side include: Nasal Cavity, Trachea, Bronchiolus, Bronchus, and Left Lung. The diagram shows the airway from the nasal cavity through the trachea and bronchi into the lungs, with the diaphragm at the base.</p>

No	Keterangan	Pembahasan
2		 <p>Diagram of the human respiratory system with labels: Rongga Hidung, Rongga Mulut, Laring, Trakea, Bronkiolus, Faring, Paru-Paru, Bronkus, Bronkiolus, Alveolus.</p>
		 <p>Detailed diagram of the lungs with labels: Lobus superior, Lobus medius, Lobus inferior, Trakea, Lobus superior, Bronkus, Bronkus Sekunder, Bronkus Tersier, Bronkiolus, Lobus inferior.</p>

