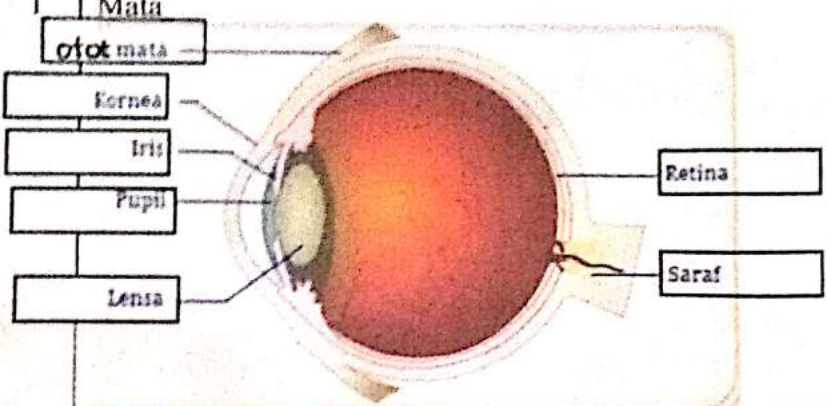
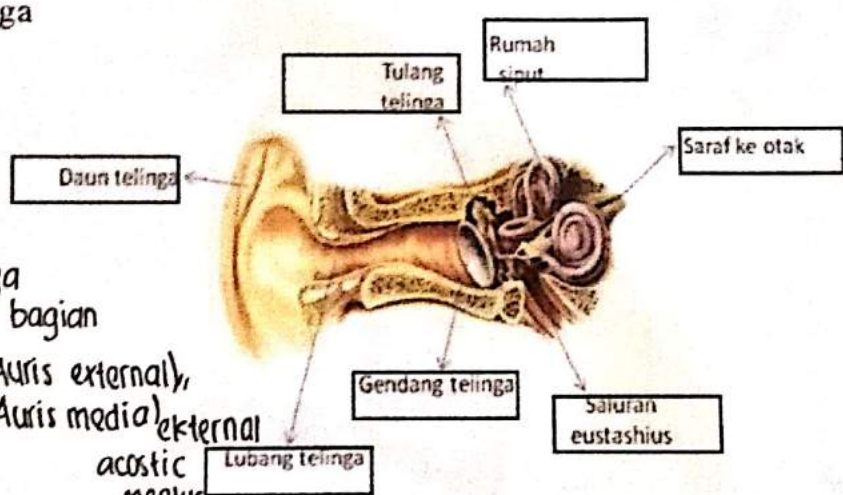
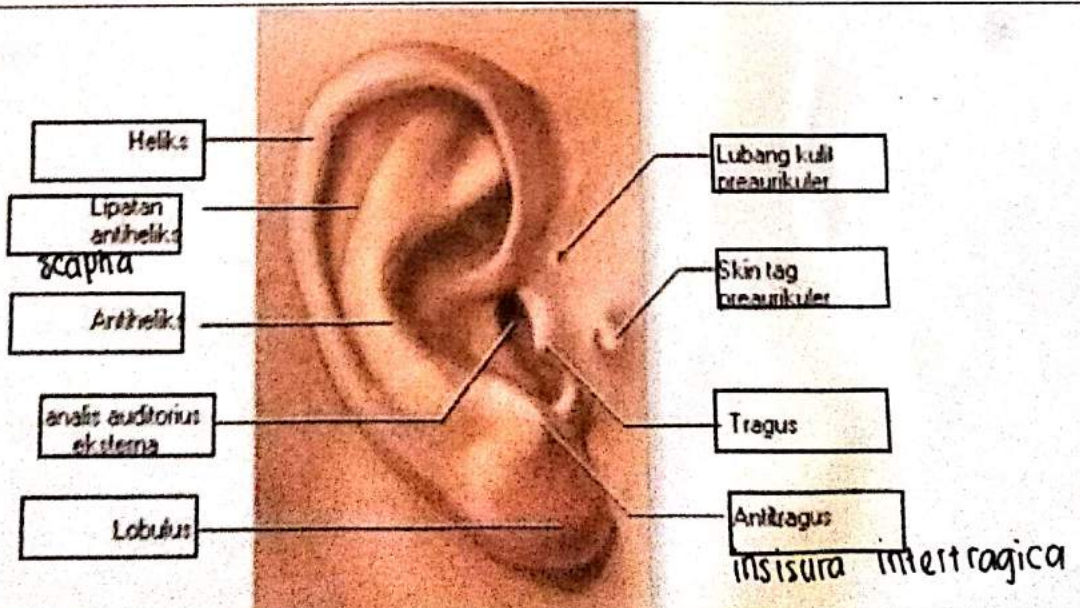


WORKSHEETS (LEMBAR KERJA)

Mata Kuliah	: Anatomi
Materi	: Anatomi Panca Indra
NIM>Nama Mahasiswa	: 2110101004. / Nabila Aulia Zwageri

No	Keterangan	Pembahasan
1	<p>Mata</p> 	
	<p>Telinga</p>  <p>telinga ada 3 bagian luar (Auris externa), tengah (Auris media) eksternal acoustic meatus</p>	
		

No	Keterangan	Pembahasan
----	------------	------------

canalis semilunaris →



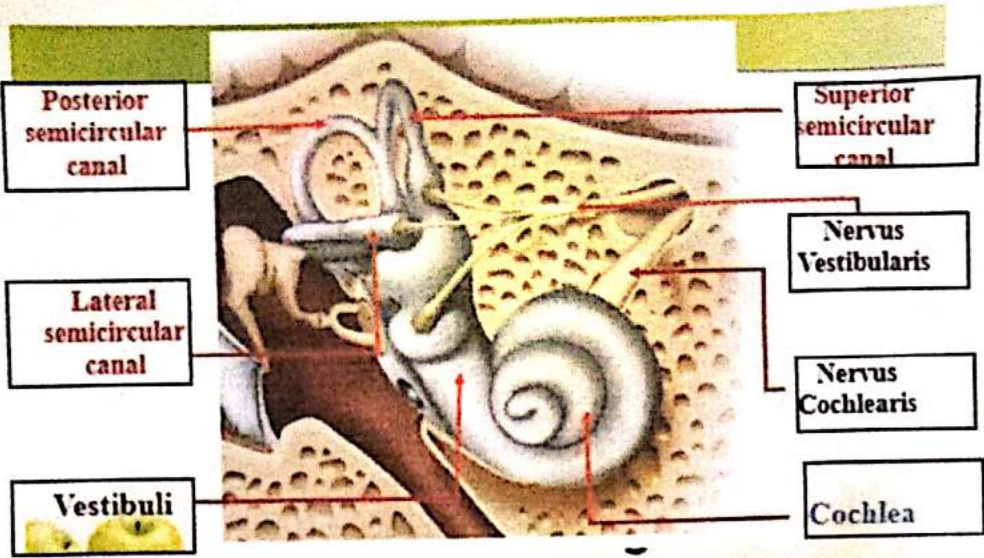

← canalis semilunaris

