WORKSHEETS (LEMBAR KERJA)

Mata Kuliah	: Anatomi
Materi	: Anatomi Panca Indra
NIM>Nama Mahasiswa	: 2110101008 / Pita Aningsih

No	Keterangan	Pembahasan
----	------------	------------

1 Mata




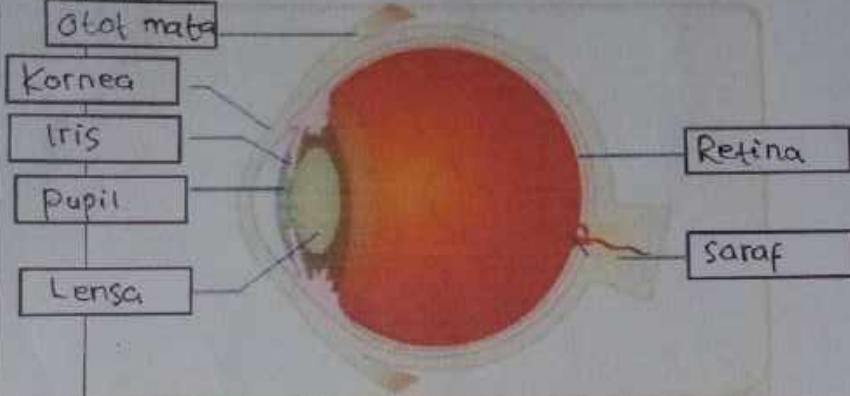

Telinga

Terdiri dari:

- Incus
- malleus
- stapes



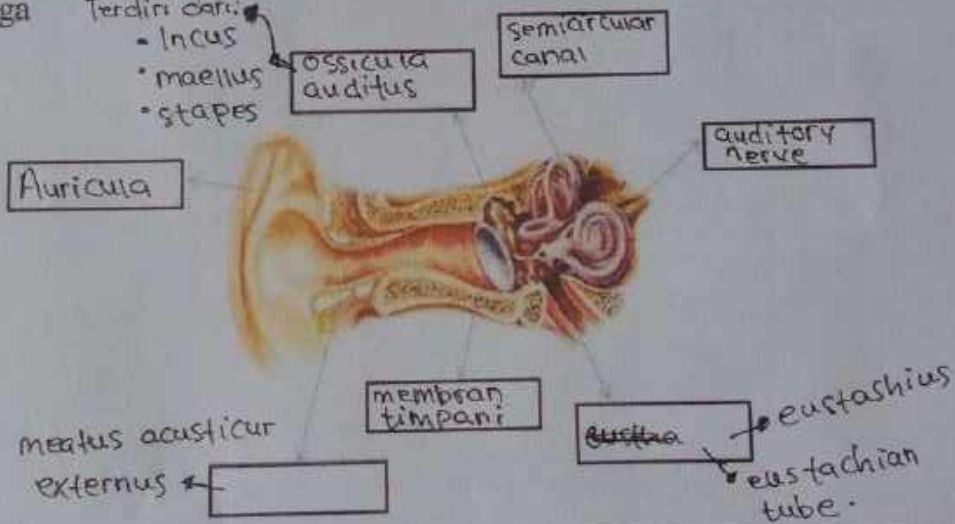

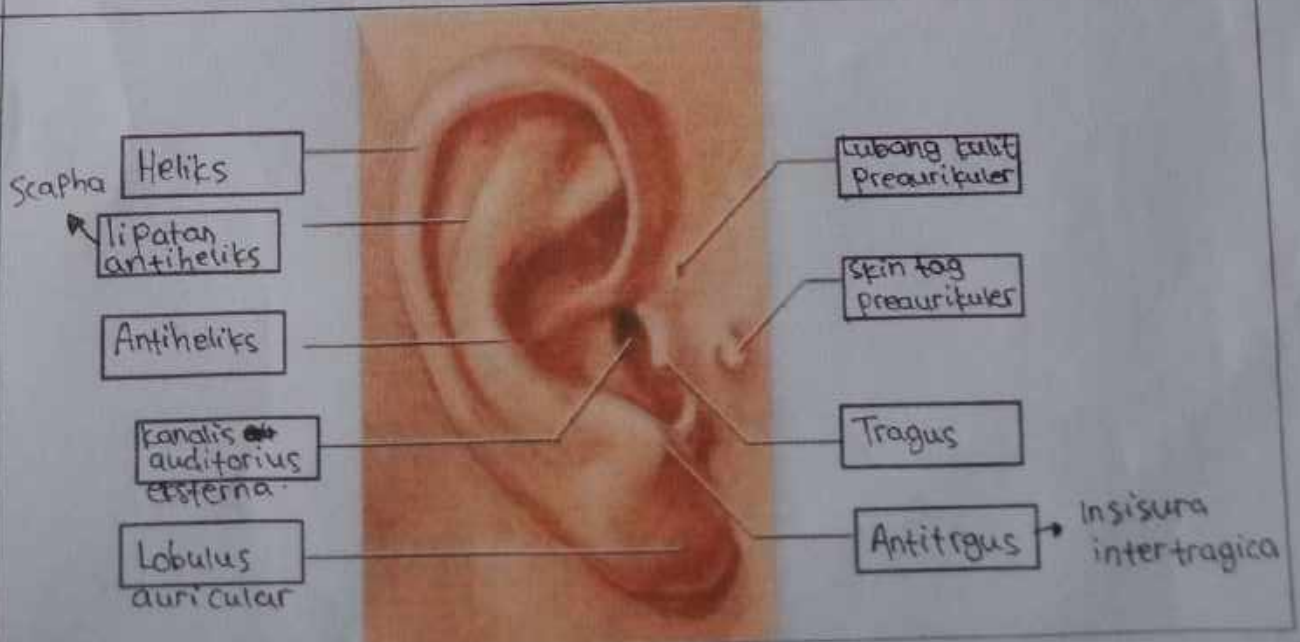

No	Keterangan	Pembahasan
		
	<p>Canalis Semicularis</p> <p>Lateral semicircular Canal</p> <p>Vestibulus</p>	<p>Canalis Semicularis</p> <p>Nervus Vestibularis</p> <p>Nervus Cochlearis</p> <p>Cochlea</p> <p>Canalis superior semicircular Canal</p>

Posterior semicircular canal

Lateral semicircular canal

