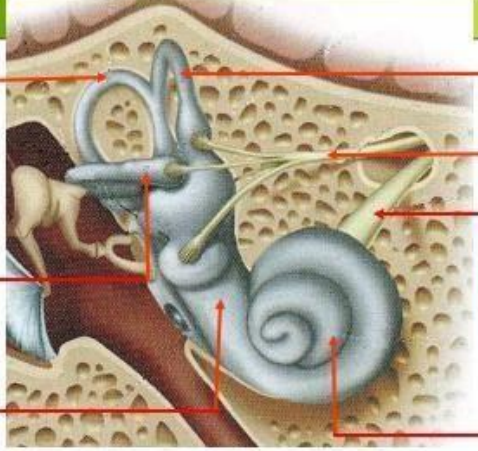
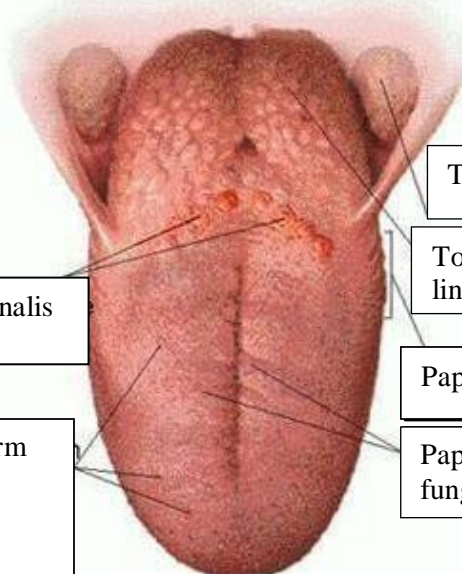


WORKSHEETS (LEMBAR KERJA)

Mata Kuliah	: Anatomi
Materi	: Anatomi Panca Indra
NIM>Nama Mahasiswa	: 2110101127/ Thasya Ananda

No	Keterangan	Pembahasan
----	------------	------------



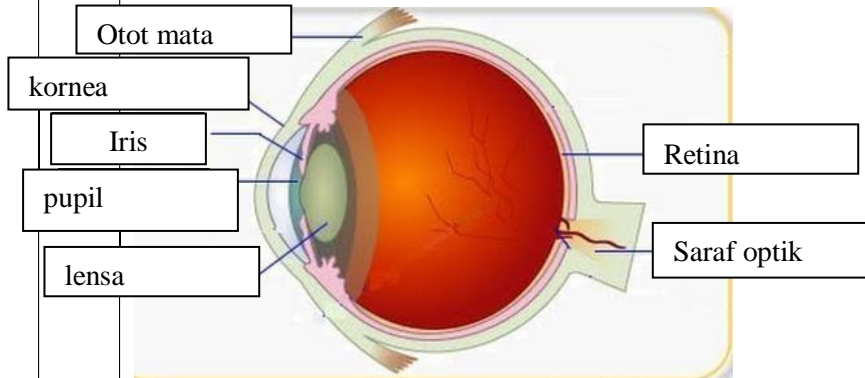

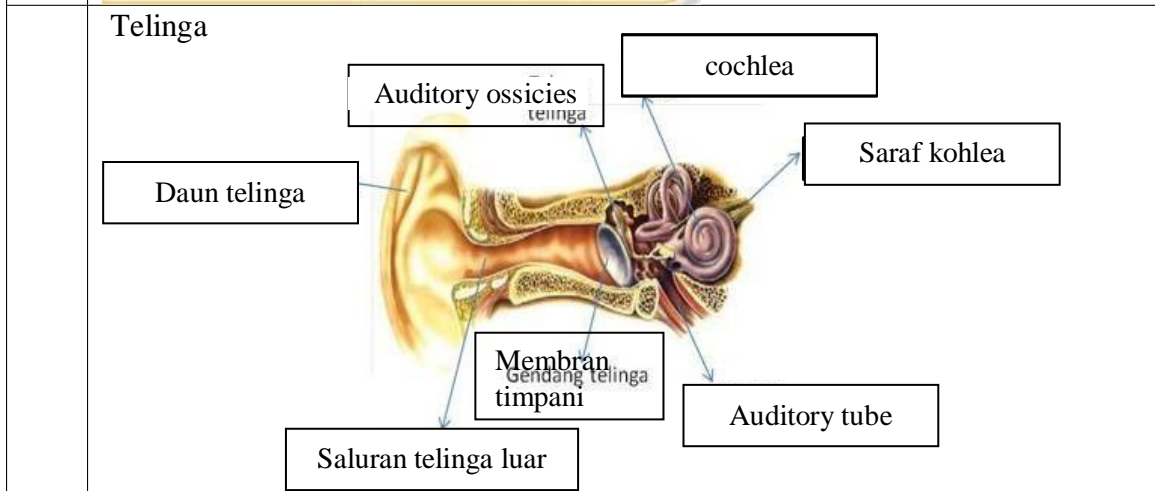

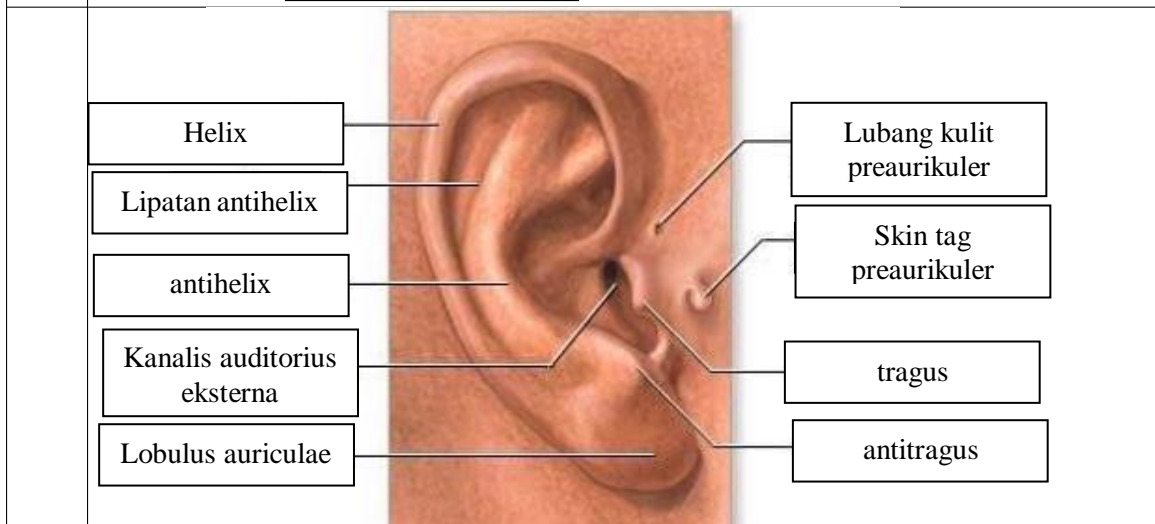

No	Keterangan	Pembahasan
	<p>posterior</p> <p>lateral</p> <p>Vestibular complex</p>	 <p>Saluran setengah lingkaran</p> <p>Saraf vestibular</p> <p>Saraf ruang siput</p> <p>Ruang siput</p>
	<p>Sulcus terminalis</p> <p>-Fungiform papillae - dorsum linguae</p>	 <p>Tonsila palatina</p> <p>Tonsila lingualis</p> <p>Papilla circumvalate</p> <p>Papilla fungiformis</p>