No	Keterangan	Pembahasan
----	------------	------------

Pectoral/shoulder girdle



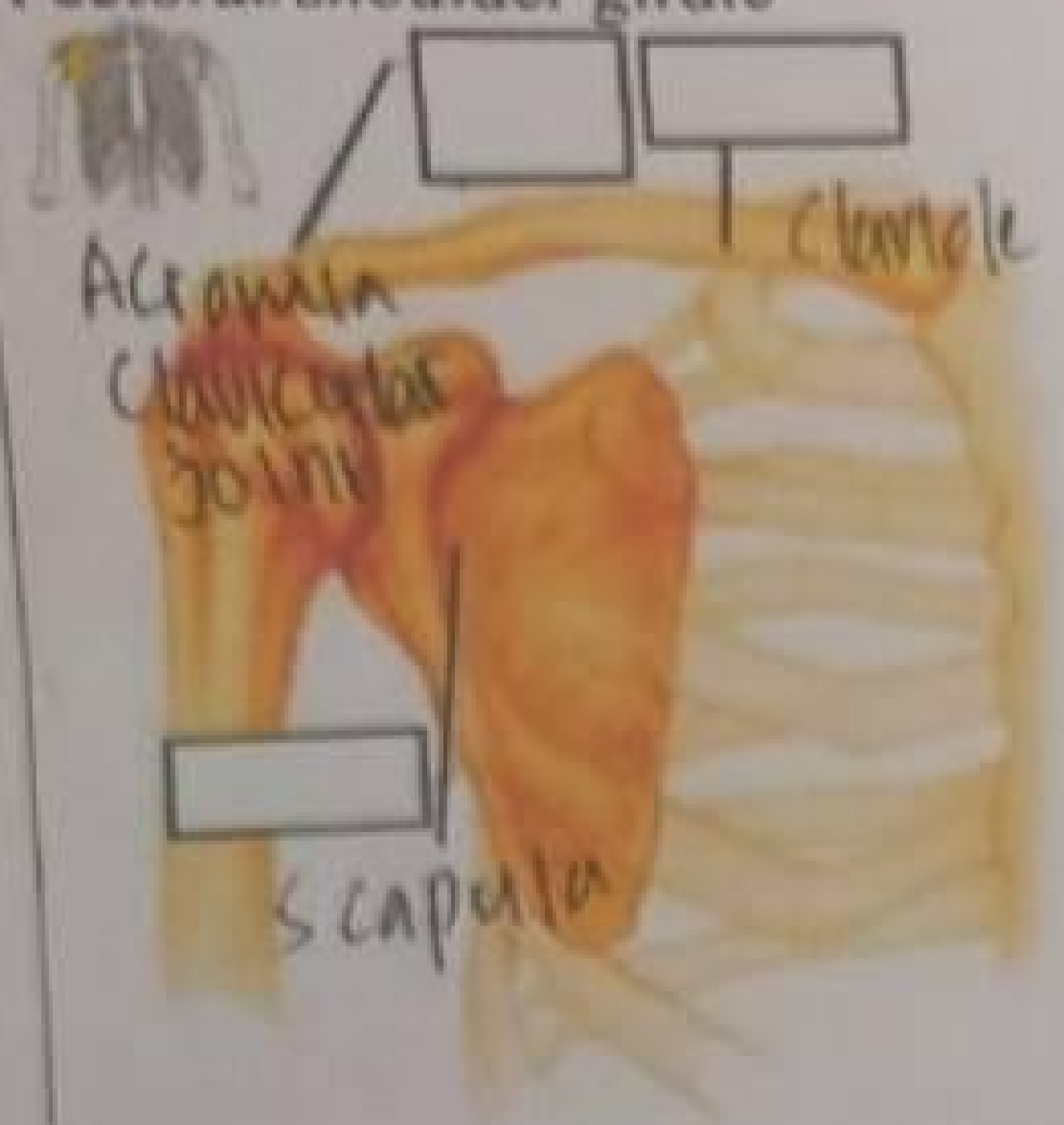

Upper limb bones



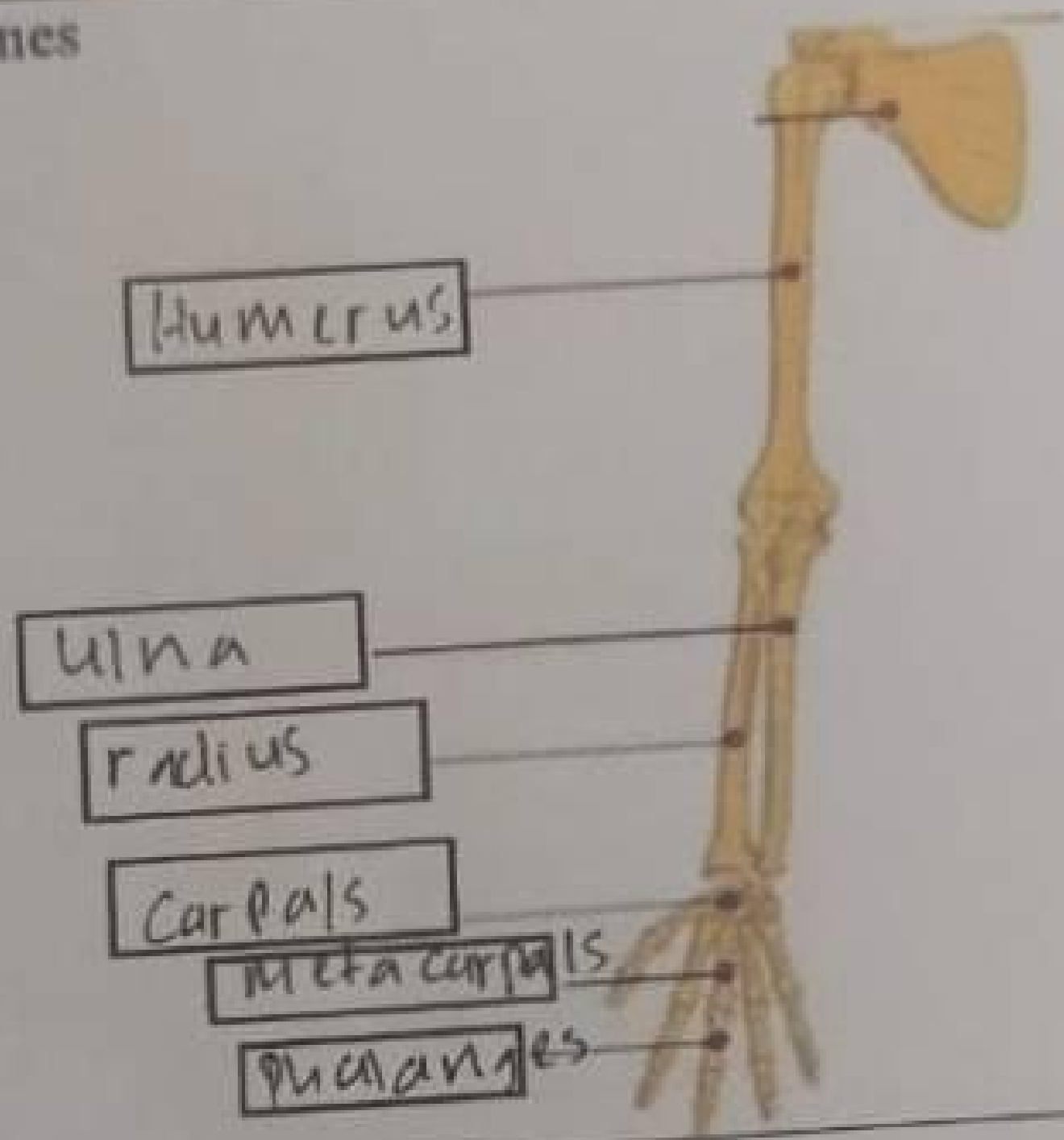

Hip/pelvis



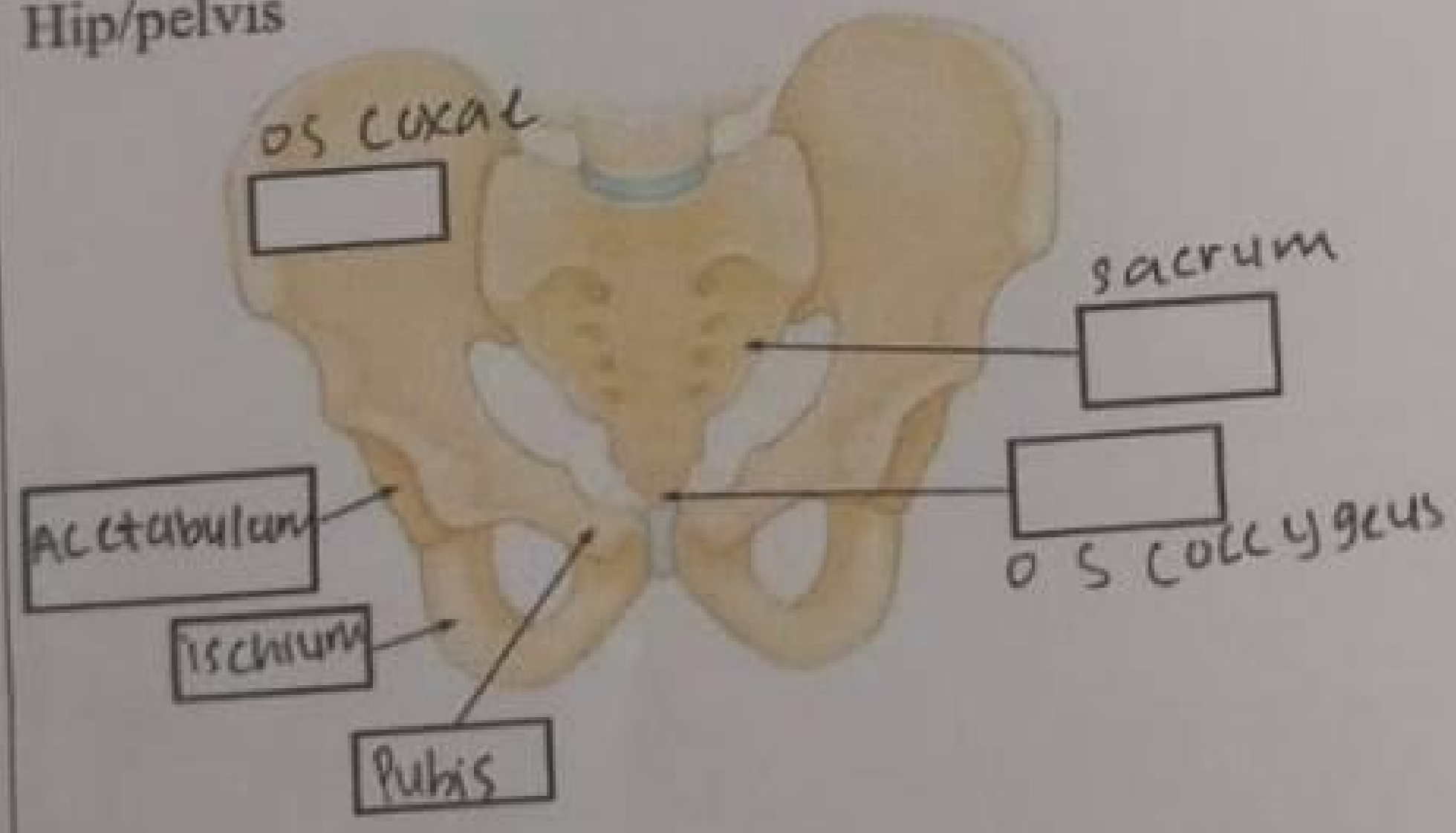

Os coxae terdiri dari
 OS ILLUM OS ISCHIUM
 dan OS PUBIS